

Menchini-Fabris et al, J Adv Periodontol Implant Dent 2026;18(4):192-S3

doi:10.34172/japid.4325

<https://japid.tbzmed.ac.ir>

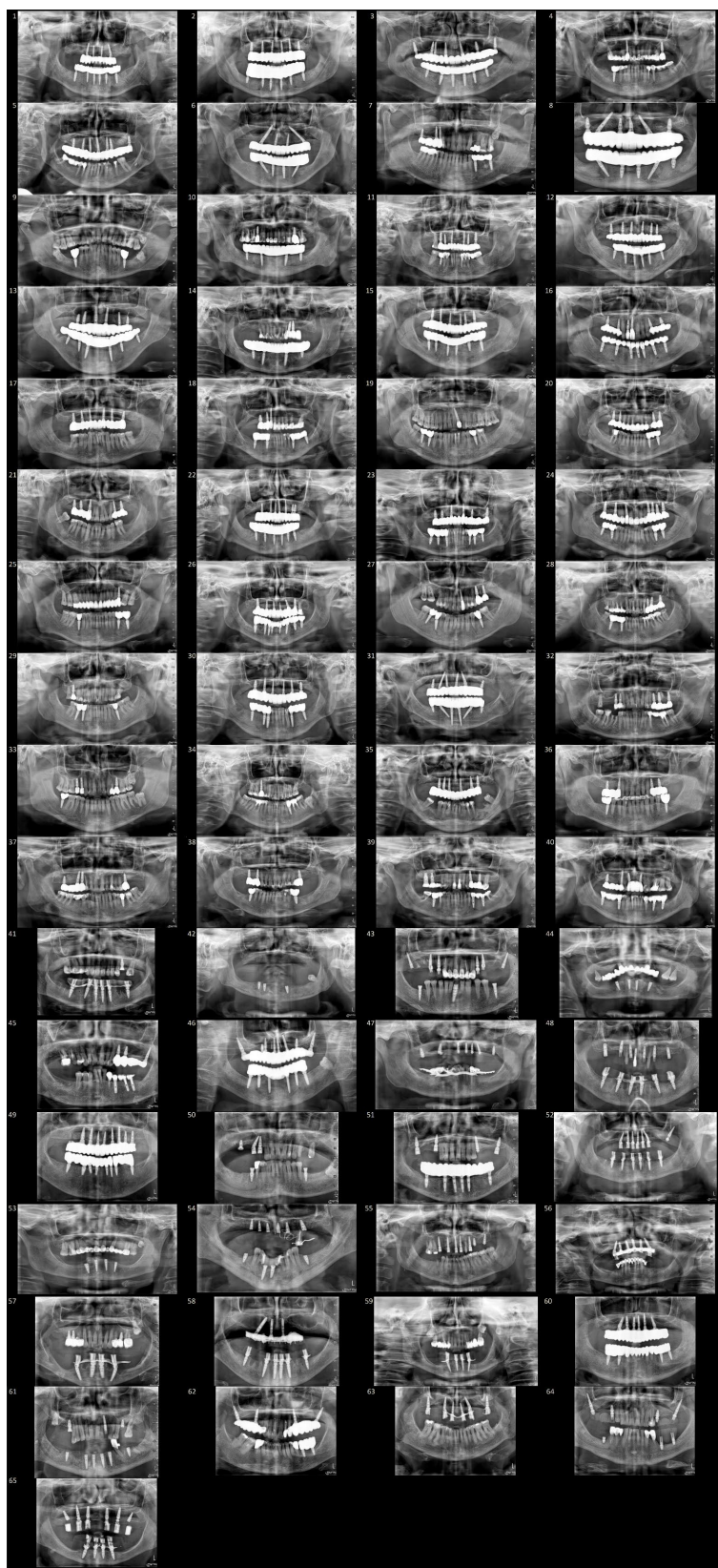

Figure S1: Orthopantomographic images (patients 1 to 65).